Nasolabial cyst



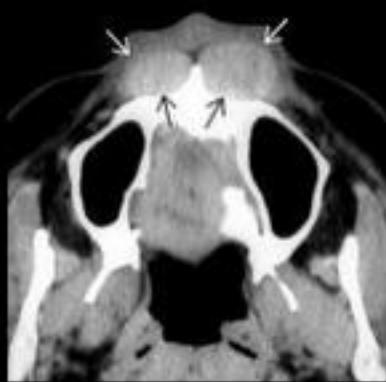

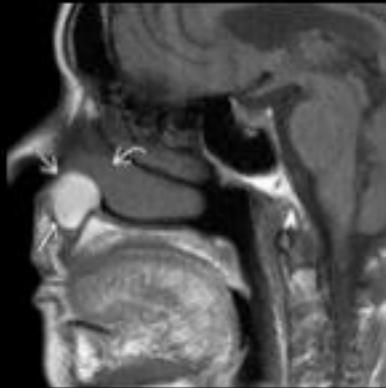

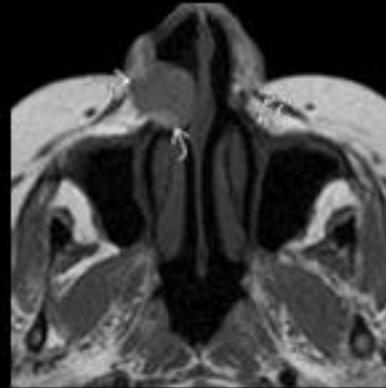

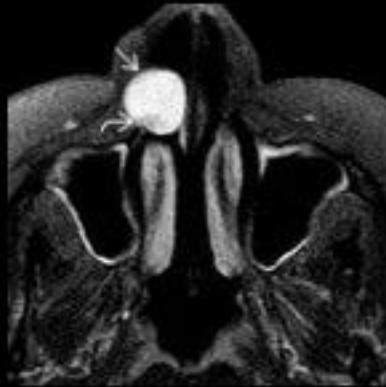

Nasolabial Cyst

- Mean age: 40 years; females = 3x males
- Present as adults
- Rare, benign, developmental cyst in nasal ala
- Synonyms: Nasoalveolar cyst, Klestadt cyst