Atlas (C1)



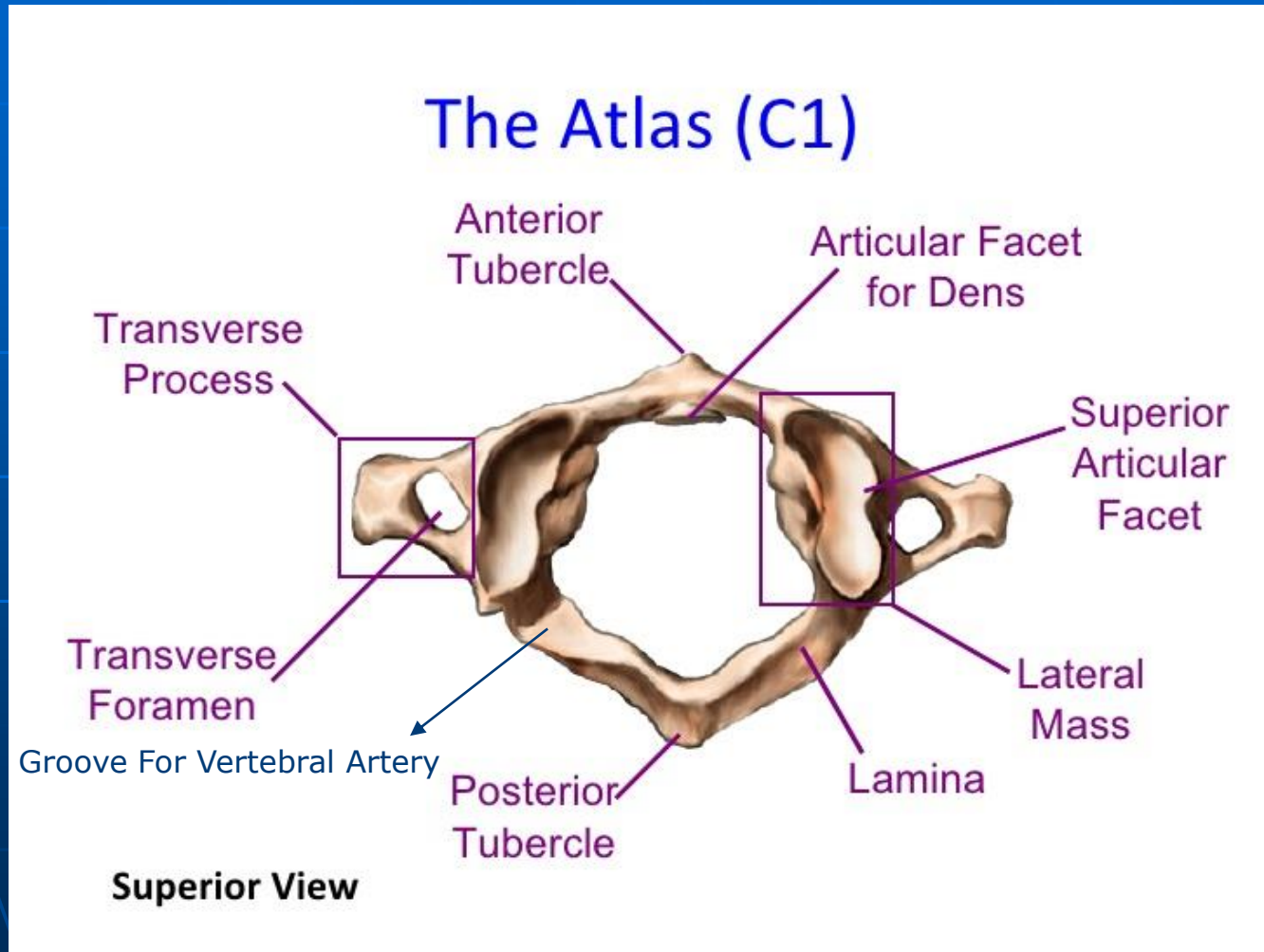

Axis (C2)

The Axis (C2)



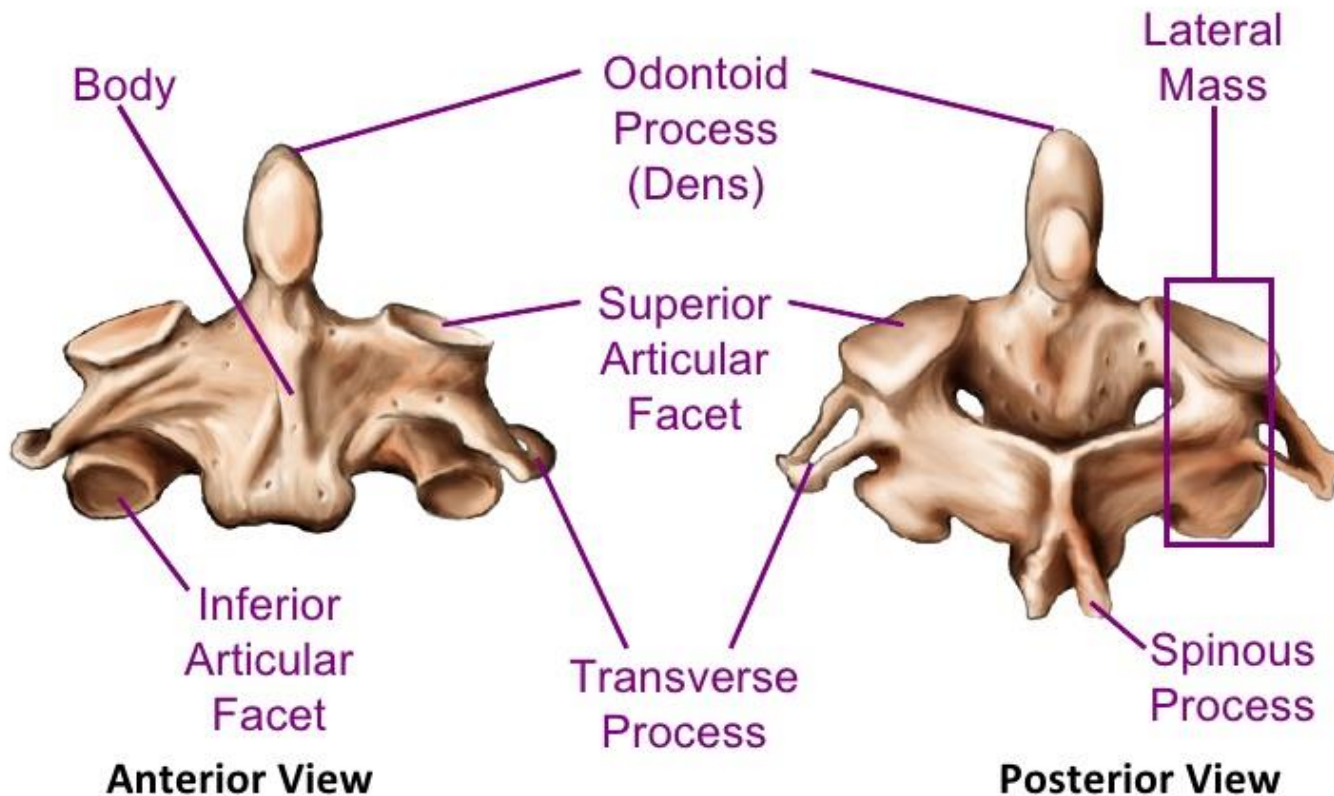

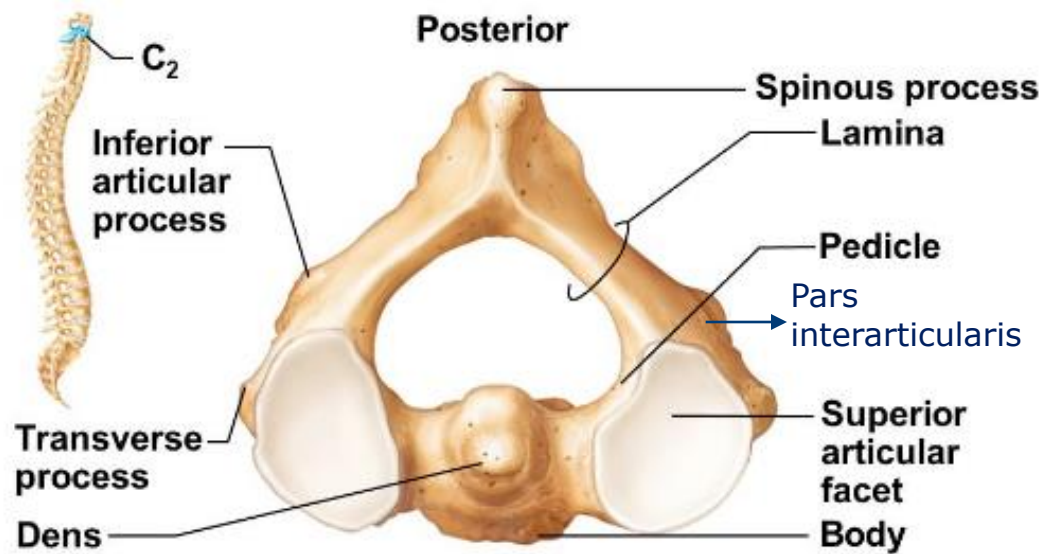

(c) Superior view of axis (C₂)

Atlas (C1 vertebra) and Axis (C2 vertebra)

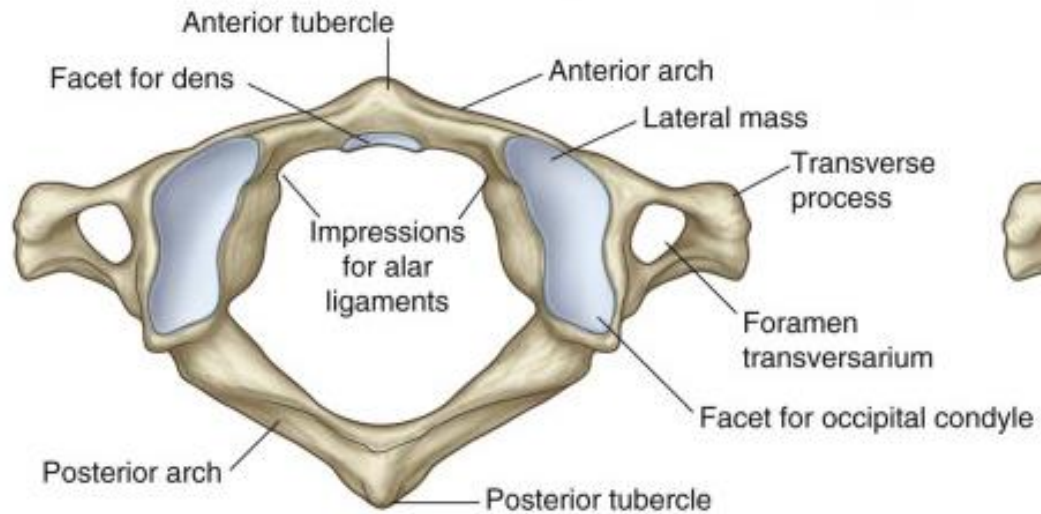

Superior view

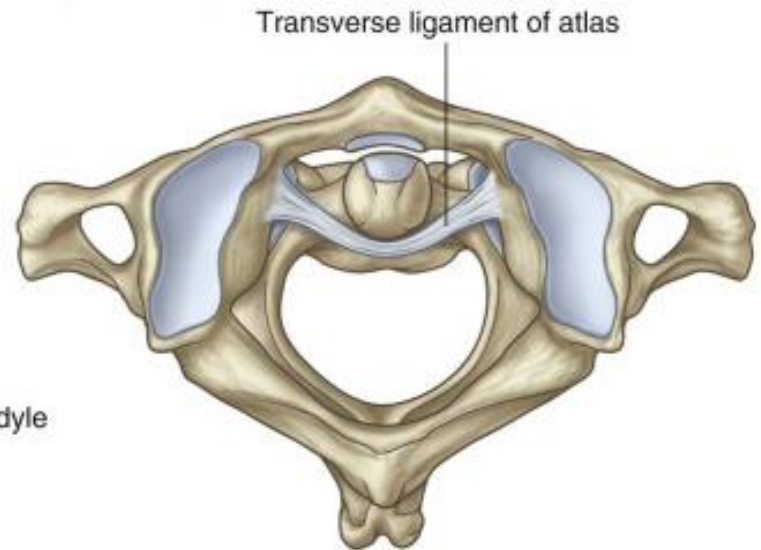

Superior view

Atlas (C1) & Axis (C2)



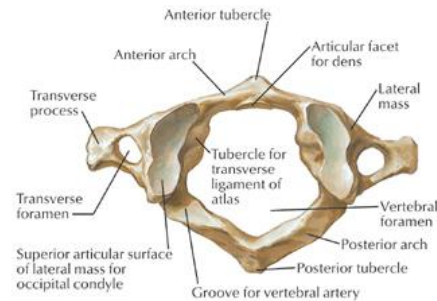

Atlas (C1): superior view



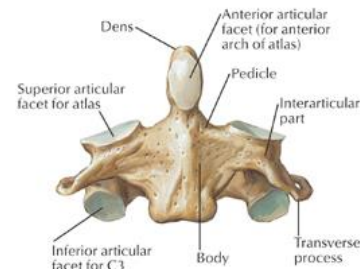

Axis (C2): anterior view



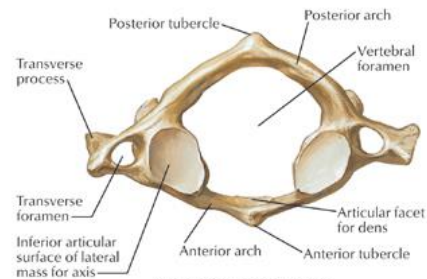

Atlas (C1): inferior view



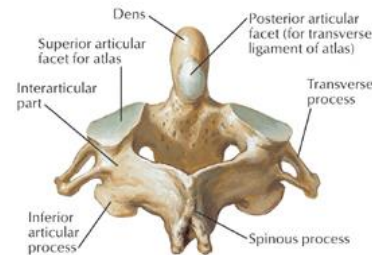

Axis (C2): posterosuperior view



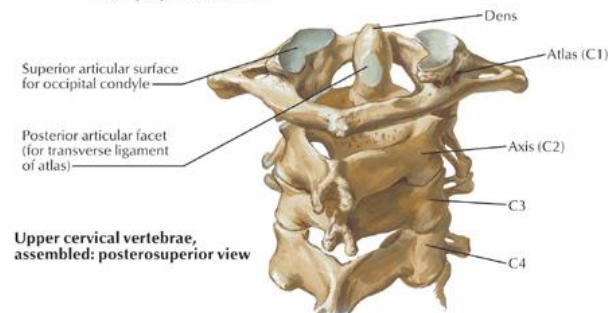

C1-C2 Ligaments

